

Violaceous haemorrhagic plaque on scalp

A 61-year-old male presented with a violaceous hyperkeratotic plaque protruding from the left side of his scalp [Figure 1]. On physical examination, the lesion was firm and about 10×10 cm in size. There were no significant skin lesions other than the one on the scalp. The patient first noticed a nodule on his scalp two months previously, which had since grown aggressively. There was foul-smelling discharge from the nodule accompanied by haemorrhagic blisters. The patient had been experiencing intermittent fevers of up to 38.5°C and

chills for a few weeks. Lab examination showed leukocytosis $(13.6 \times 10^9/L)$ and the C-reactive protein level was 153 mg/L. Microbiological swabs from the discharge and the cultures from the haemorrhagic blister, both grew *Enterococcus faecalis*, which was sensitive to ampicillin/sulbactam. However, there was no bacterial or fungal growth in his peripheral blood culture.

What is Your Diagnosis?

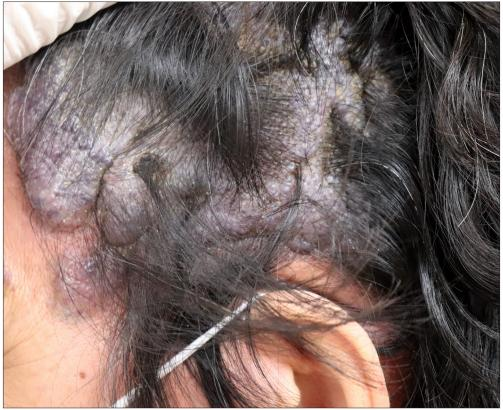

Figure 1: Diffuse, violaceous, and hyperkeratotic haemorrhagic plaque on the left side of the scalp

How to cite this article: Park JW, Han HS, Li K, Seo SJ. Violaceous haemorrhagic plaque on scalp. Indian J Dermatol Venereol Leprol 2023;89: 603–5.

Received: April, 2021 Accepted: January, 2022 EPub Ahead of Print: August, 2022 Published: June, 2023

DOI: 10.25259/IJDVL_389_2021 **PMID**: 35962488

This is an open-access article distributed under the terms of the Creative Commons Attribution-Non Commercial-Share Alike 4.0 License, which allows others to remix, transform, and build upon the work non-commercially, as long as the author is credited and the new creations are licensed under the identical terms.

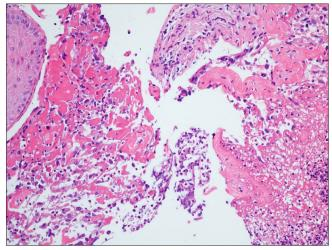

 $\label{eq:Figure 2a: Irregularly anastomosing vascular channels lined by atypical endothelial cells dissecting between the collagen bundles (H\&E, ×200)$

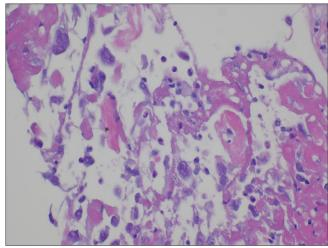

Figure 2b: Tumour cells were plump and pleomorphic, showing prominent nucleoli (H&E, $\times 400$)

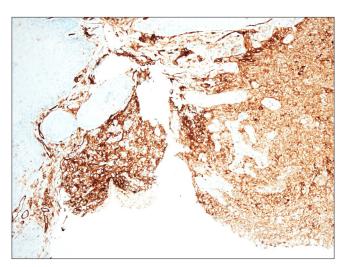

Figure 2c: Tumour cells were positive for CD31 (×200)

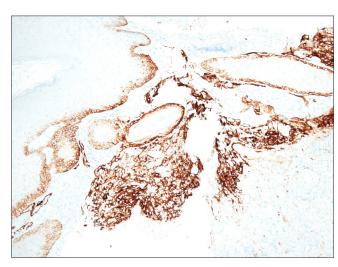

Figure 2d: Tumour cells were positive for D2-40 (×200)

Diagnosis

Cutaneous angiosarcoma.

Histopathological examination revealed irregularly anastomosing vascular channels lined by atypical endothelial cells dissecting between the collagen bundles [Figure 2a]. Lining cells were plump and pleomorphic, showing prominent nucleoli [Figure 2b]. The lining cells were positive for both CD31 [Figure 2c] and D2-40 [Figure 2d].

Magnetic resonance imaging (MRI) showed involvement of subcutaneous tissue with internal haemorrhage and necrosis. Two weeks after debridement of the necrotic tissue and treatment with systemic antibiotics, the lesion showed improvement with normalised leukocyte count and c-reactive protein (CRP). However, on staging workup, image showed multiple metastatic lesions in both lungs and the thoracic and cervical spine. Despite palliative weekly paclitaxel, the patient passed away.

In our case, MRI of the lesion showed involvement of subcutaneous tissue with internal haemorrhage and necrosis. The patient was referred to the department of plastic surgery. Two weeks after debridement of the necrotic tissue and treatment with systemic antibiotics (ampicillin/sulbactam), the lesion showed improvement with a normalised leukocyte count $(5.64 \times 109/L)$ and CRP (0.9 mg/L).

On oncology evaluation and staging workup, imaging showed multiple metastatic lesions in both lungs and the thoracic and cervical spine. Due to the poor survival rate of metastatic angiosarcoma, the patient received palliative weekly paclitaxel.

Discussion

Angiosarcomas are rare malignant tumours of endothelial cell origin with poor prognosis, frequent recurrence and high metastatic potential. Cutaneous angiosarcomas typically appear as single or multiple erythematous patches or plaques, most frequently on the face, scalp, and neck. However, histopathologic evaluation is essential for the diagnosis because clinical manifestations of cutaneous angiosarcomas vary and the diagnosis is often delayed.^{1,2}

Complicated skin and soft tissue infections may result from an invasion of pathogens through disruptions of the skin or soft tissue structure.³ Factors such as damage to the epidermis, high concentrations of bacteria and inadequate blood supply may contribute to an increased risk of infection, making the skin and soft tissue more vulnerable to microbial invasion.⁴ In our case, the angiosarcoma had grown aggressively in two months and there was discharge from an ulcerative lesion on the tumour. Consequently, the skin barrier would have been damaged and this along with the inadequate blood supply to the tumour could have been pre-disposing factors for microbial invasion.

Accurate diagnosis involving assessment of severity, risk factors and identification of causative microorganisms are important for the prevention of further complications. Aggressive surgical debridement of the necrotic tissue is preferred to arrest the spread of infection and promote wound healing. Together with surgical intervention, broad-spectrum antibiotic therapy and physiological supportive care are fundamental pillars of complicated skin and soft tissue infection management.

The diagnosis of angiosarcoma can be delayed because of its rarity and varied clinical presentations. Prompt evaluation with histological examination and immunohistochemical staining is important if angiosarcoma is suspected. Furthermore, clinicians must be aware that the tumour can lead to a complicated soft tissue infection and appropriate management is necessary to improve the patient's quality of life.

Declaration of patient consent

The authors certify that they have obtained all appropriate patient consent forms.

Financial support and sponsorship Nil.

Conflicts of interest

There are no conflicts of interest.

Jae Wan Park, Hye Sung Han, Kapsok Li, Seong Jun Seo

Department of Dermatology, Chung-Ang University Hospital, Heukseok-dong, Dongjak-gu, Seoul, Republic of Korea

Corresponding author:

Prof. Seong Jun Seo,

Department of Dermatology, Chung-Ang University Hospital, Heukseok-dong, Dongjak-ku, Seoul, Korea, Republic of Korea. drseo@cau.ac.kr

References

- Ishida Y, Otsuka A, Kabashima K. Cutaneous angiosarcoma: Update on biology and latest treatment. Curr Opin Oncol 2018;30:107–12.
- Fujisawa Y, Yoshino K, Fujimura T, Nakamura Y, Okiyama N, Ishitsuka Y, et al. Cutaneous angiosarcoma: The possibility of new treatment options especially for patients with large primary tumor. Front Oncol 2018;8:46.
- Turina M, Cheadle WG. Clinical challenges and unmet needs in the management of complicated skin and skin structures, and soft tissue infections. Surg Infect (Larchmt) 2005;6:s23–36.
- Coates M, Blanchard S, MacLeod AS. Innate antimicrobial immunity in the skin: A protective barrier against bacteria, viruses, and fungi. PLoS Pathog 2018;14:e1007353.
- Leong HN, Kurup A, Tan MY, Kwa ALH, Liau KH, Wilcox MH. Management of complicated skin and soft tissue infections with a special focus on the role of newer antibiotics. Infect Drug Resist 2018;11:1959–74.
- Figtree M, Konecny P, Jennings Z, Goh C, Krilis SA, Miyakis S. Risk stratification and outcome of cellulitis admitted tohospital. J Infect 2010;60:431–9.