### Letter to the Editor

**Diagnostic Genetics** 



Ann Lab Med 2017;37:559-562 https://doi.org/10.3343/alm.2017.37.6.559 ISSN 2234-3806 eISSN 2234-3814

## ANNALS OF LABORATORY MEDICINE

## A Case of Antley-Bixler Syndrome With a Novel Likely Pathogenic Variant (c.529G>C) in the *POR* Gene

Jongwon Oh, M.D.<sup>1</sup>, Ju-Sun Song, M.D.<sup>1</sup>, Jong Eun Park, M.D.<sup>1</sup>, Shin Yi Jang, Ph.D.<sup>2</sup>, Chang-Seok Ki, M.D.<sup>1</sup>, and Duk-Kyung Kim, M.D.<sup>2</sup>

Department of Laboratory Medicine and Genetics<sup>1</sup>, Samsung Medical Center, Sungkyunkwan University School of Medicine, Seoul; Division of Cardiology<sup>2</sup>, Department of Medicine, Heart Vascular Stroke Institute, Samsung Medical Center, Sungkyunkwan University School of Medicine, Seoul, Korea

Dear Editor,

Antley-Bixler syndrome (ABS) is a rare congenital multiple malformation syndrome caused by mutations in fibroblast growth factor receptor 2 (*FGFR2*) and cytochrome p450 oxidoreductase (*POR*) genes [1-3]. *FGFR2*-related ABS is autosomal dominant, while *POR*-related ABS is autosomal recessive. In addition to skeletal malformations, *POR* mutation also causes glucocorticoid deficiency and congenital adrenal hyperplasia with ambiguous genitalia in both sexes [4, 5].

*FGFR2* encodes a transmembrane receptor tyrosine kinase, and *POR* encodes cytochrome p450 oxidoreductase, which transfers electrons to microsomal enzymes, including three steroidogenic enzymes: P450c17 ( $17\alpha$ -hydroxylase/17,20 lyase), P450c21 (21-hydroxylase), and P450aro (aromatase) [6].

In Korea, one case of *FGFR2*-related ABS and two cases of *POR*-related ABS have been reported thus far [7, 8]. Here we present a patient with ABS carrying a novel likely pathogenic variant in the *POR* gene.

A 21-yr-old woman with delayed puberty, loss of pubic hair, and skeletal anomalies presented to the Department of Medicine, Heart Vascular Stroke Institute of Samsung Medical Center, Seoul, Korea. She was of normal stature and development, compared with general Korean standards. Her prenatal history was unremarkable. Mild facial dysmorphism was noted: micrognathia, high arched palate, and low-set deformed ears. Multiple skeletal abnormalities, including shortening of the fourth metatarsal bones, delayed closure of the hand and foot growth plates, and bilateral elbow dysplasia, were observed (Fig. 1). Ultrasonography revealed an underdeveloped uterus. Although baseline 17-α-OH-progesterone level was elevated to 531 ng/dL, adrenocorticotropic hormone (ACTH) was within the normal range (27.1 pg/mL). In the rapid ACTH test, cortisol level decreased from 14.6 µg/dL to 13.1 µg/dL, and aldosterone level increased from 71.0 ng/dL to 102.7 ng/dL. On the basis of the clinical signs of skeletal anomaly and secondary amenorrhea, the patient was suspected of having ABS. However, compared

Received: March 5, 2017 Revision received: March 29, 2017 Accepted: July 10, 2017

Corresponding author: Chang-Seok Ki

Department of Laboratory Medicine and Genetics, Samsung Medical Center, Sungkyunkwan University School of Medicine, 81 Irwon-ro, Gangnam-gu, Seoul 06351, Korea Tel: +82-2-3410-2709, Fax: +82-2-3410-2719, E-mail: changski@skku.edu

**Co-corresponding author:** Duk-Kyung Kim

Division of Cardiology, Department of Medicine, Samsung Medical Center, Sungkyunkwan University School of Medicine, Heart Vascular and Stroke Institute Imaging Center, Samsung Medical Center, Sungkyunkwan University School of Medicine, 81 Irwon-ro, Gangnam-gu, Seoul 06351, Korea Tel: +82-2-3410-3419, Fax: +82-2-3410-3849, E-mail: dukkyung.kim@gmail.com

#### © Korean Society for Laboratory Medicine.

This is an Open Access article distributed under the terms of the Creative Commons Attribution Non-Commercial License (http://creativecommons.org/licenses/by-nc/4.0) which permits unrestricted non-commercial use, distribution, and reproduction in any medium, provided the original work is properly cited.

#### ANNALS OF LABORATORY MEDICINE

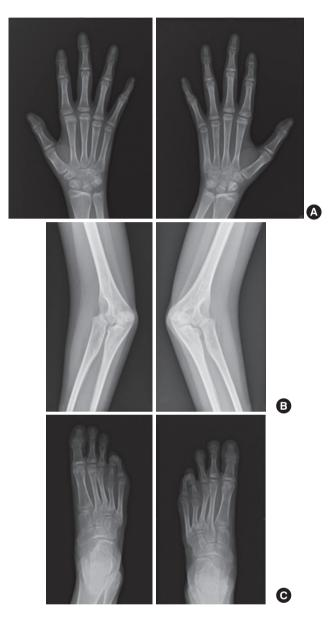

**Fig. 1.** Radiographs of the patient's hands, elbows, and feet. X-rays showing arachnodactyly of the hands (A), bilateral elbow dysplasia and subluxation of the proximal radioulnar joint (B), and bilateral shortening and clinodactyly of the fourth metatarsal bones (C).

with previous reports, this patient had a relatively weak phenotype with respect to impaired sexual development and steroidogenesis. We performed exome sequencing instead of targeted Sanger sequencing for the following reasons: (1) the patient had a mild phenotype; (2) the *FGFR2* and *POR* genes contain a large number of exons, and conventional gene-by-gene sequencing would be more expensive and time-consuming than exome sequencing, and (3) exome sequencing would allow for the analysis of new ABS candidate genes.

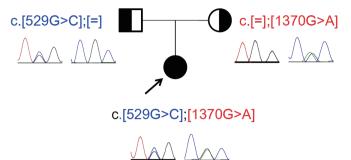

**Fig. 2.** Partial genomic DNA sequences from the *POR* genes of the patient and her parents. The patient has compound heterozygous mutations, c.529G>C and c.1370G>A, which are carried by her father and mother, respectively. Symbol [=] means wild type.

After obtaining informed consent, genomic DNA was extracted and purified by using the Agilent SureSelect Human All Exon v5 Kit (Agilent Technologies, Santa Clara, CA, USA) and sequenced on a HiSeq 2000 platform (Illumina, Inc., San Diego, CA, USA). By exome sequencing, a known *POR* pathogenic variant, NM\_ 000941.2: c.1370G>A (p.Arg457His) and a novel *POR* missense variant, c.529G>C expected to cause an amino acid substitution (p.Gly177Arg), were identified in the proband. There were no suspected pathogenic variants in the *FGFR2* gene. Sanger sequencing validated the c.529G>C (p.Gly177Arg) and c.1370G>A (p.Arg457His) variants in the *POR* gene. Analysis of her parents confirmed that the c.529G>C (p.Gly177Arg) variant was inherited from the father, and c.1370G>A (p.Arg457His) from the mother (Fig. 2).

The c.1370G>A (p.Arg457His) variant has been reported in Korean patients with ABS, and is a known global founder mutation causing ABS [7-9]. The p.Gly177Arg variant was absent from the single nucleotide polymorphism database (dbSNP) (build 149), the Exome Aggregation Consortium (http://exac. broadinstitute.org/), and the Korean reference genome databases. In silico analysis, with both SIFT (http://sift.bii.a-star.edu. sg/index.html) and PolyPhen-2 (http://genetics.bwh.harvard. edu/pph2/), predicted p.Gly177Arg to be deleterious. Thus, we conclude that this variant is likely pathogenic [10].

*POR*-related ABS is usually diagnosed at a younger age relative to *FGFR2*-related ABS, because it causes congenital adrenal hyperplasia. However, the present case had a relatively weak phenotype and was diagnosed over the age of 20 years. Nevertheless, the clinical features of this patient were similar to those reported for *POR* mutations relative to *FGFR2* mutations (Table 1).

In conclusion, we have identified a novel, likely pathogenic variant (c.529G>C; p.Gly177Arg) in the *POR* gene and this is



#### Table 1. Clinical presentation of patients with Antley-Bixler syndrome

	This case	Korea Ko <i>et al</i> , (2009) [7]	Korea Woo <i>et al,</i> (2016) [8]	Korea Woo <i>et al,</i> (2016) [8]	Frequency (%) (n = 24) Adachi <i>et al,</i> (2004) [5]	Frequency (%) (n = 7) Adachi <i>et al,</i> (2004) [5]
Gene	POR	POR	POR	FGFR2	POR	FGFR2
Craniofacial						
Brachycephaly	-	+	-	-	92	57
Craniosynostosis	-	+	+	+	79	100
Midface hypoplasia	+	+	+	+	96	86
Proptosis	-	+	+	+	83	57
Distinctive nose	-	+	-	-	83	43
Dysplastic ears	+	+	+	-	96	43
Choanal stenosis	-	-	+	-	58	57
Hydrocephalus	-	-	-	-	25	57
Musculoskeletal						
Radiohumeral synostosis	-	+	+	+	96	100
Multiple joint contractures	+	+	+	+	83	29
Femoral bowing	-	+	-	-	79	0
Neonatal fractures	-	-	-	-	54	0
Vertebral anomalies	-	-	-	-	21	43
Arachnodactyly	+	-	-	-	71	0
Camptodactyly	-	+	-	-	54	0
Rocker-bottom feet	-	-	-	-	46	0
Urogenital						
Urinary tract abnormality	-	+	-	-	50	0
Genital hypoplasia/male	-	-	+	-	67	0
Cryptorchidism	-	-	+	-	67	0
Hypoplastic labia majora	-	-	-	-	44	0
Fused labia minora	-	+	-	-	61	0
Clitoromegaly	-	-	-	-	61	0
Hypoplastic vagina/uterus	+	-	-	-	44	0
Other						
Imperforate anus	-	-	-	-	17	0
Heart defect	-	-	-	+	21	43
Maternal virilization in pregnancy	-	-	-	-	8	0

+, finding present; -, finding absent.

the third reported case of ABS in Korea. This report will contribute to a better understanding of the genetic background of Korean patients with ABS.

# Authors' Disclosures of Potential Conflicts of Interest

No potential conflicts of interest relevant to this article were reported.

#### REFERENCES

- Chun K, Siegel-Bartelt J, Chitayat D, Phillips J, Ray PN. FGFR2 mutation associated with clinical manifestations consistent with Antley-Bixler syndrome. Am J Med Genet 1998;77:219-24.
- Miller WL. P450 oxidoreductase deficiency: a new disorder of steroidogenesis with multiple clinical manifestations. Trends Endocrinol Metab 2004;15:311-5.
- Flück CE, Tajima T, Pandey AV, Arlt W, Okuhara K, Verge CF, et al. Mutant P450 oxidoreductase causes disordered steroidogenesis with and without Antley-Bixler syndrome. Nat Genet 2004;36:228-30.
- 4. Reardon W, Smith A, Honour JW, Hindmarsh P, Das D, Rumsby G, et



al. Evidence for digenic inheritance in some cases of Antley-Bixler syndrome? J Med Genet 2000;37:26-32.

- Adachi M, Tachibana K, Asakura Y, Yamamoto T, Hanaki K, Oka A. Compound heterozygous mutations of cytochrome P450 oxidoreductase gene (POR) in two patients with Antley–Bixler syndrome. Am J Med Genet A 2004;128A:333-9.
- Sahakitrungruang T, Huang N, Tee MK, Agrawal V, Russell WE, Crock P, et al. Clinical, genetic, and enzymatic characterization of P450 oxidoreductase deficiency in four patients. J Clin Endocrinol Metab 2009;94: 4992-5000.
- Ko JM, Cheon CK, Kim GH, Yoo HW. A case of Antley-Bixler syndrome caused by compound heterozygous mutations of the cytochrome P450

oxidoreductase gene. Eur J Pediatr 2009;168:877-80.

- Woo H, Ko JM, Shin CH, Yang SW. Two cases of Antley-Bixler syndrome caused by mutations in different genes, FGFR2 and POR. J Genet Med 2016;13:31-5.
- Adachi M, Asakura Y, Matsuo M, Yamamoto T, Hanaki K, Arlt W. POR R457H is a global founder mutation causing Antley–Bixler syndrome with autosomal recessive trait. Am J Med Genet A 2006;140:633-5.
- Richards S, Aziz N, Bale S, Bick D, Das S, Gastier-Foster J, et al. Standards and guidelines for the interpretation of sequence variants: a joint consensus recommendation of the American College of Medical Genetics and Genomics and the Association for Molecular Pathology. Genet Med 2015;17:405-24.